Crunch Time! Facial Injuries

Jeff Myers, DO, EdM, EMT-P, FAEMS Clinical Assistant Professor Emergency Medicine Campbell University School of Osteopathic Medicine





Identify common facial injuries

• Explain prehospital management

• Determine appropriate disposition







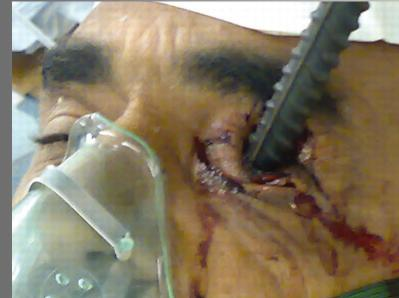

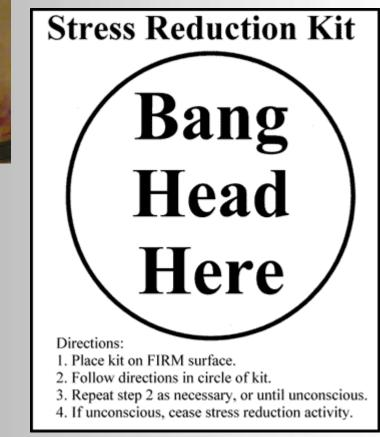



ANATOMY



Bony Anatomy

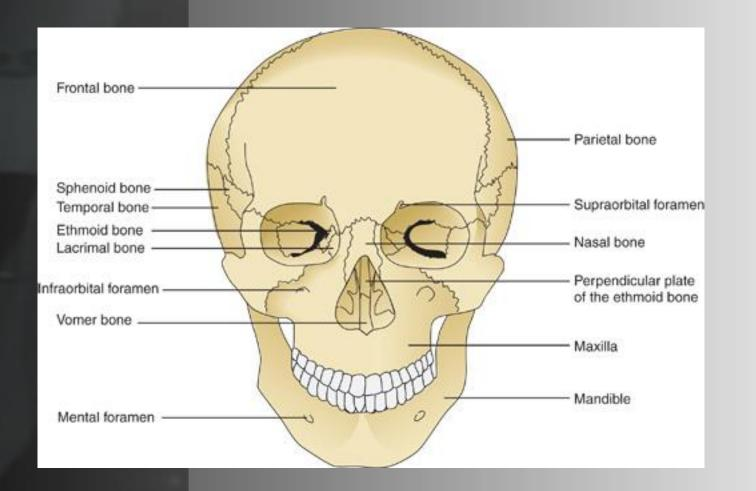



Vascular Anatomy

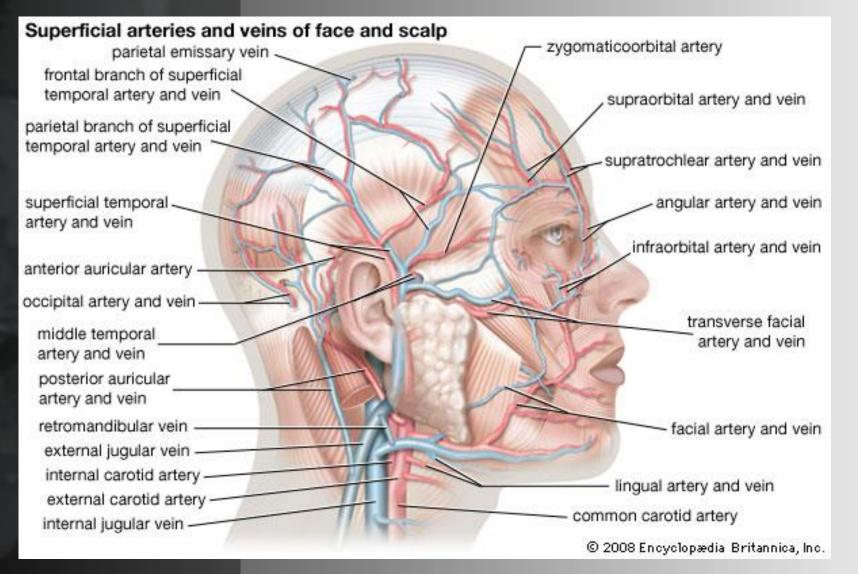



Facial Nerves

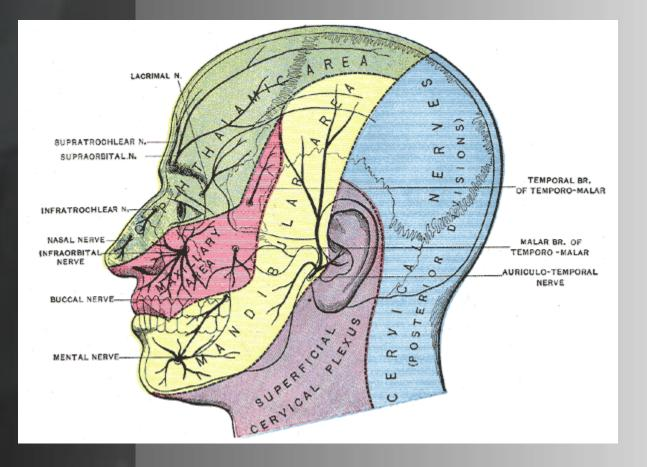





Eye Anatomy

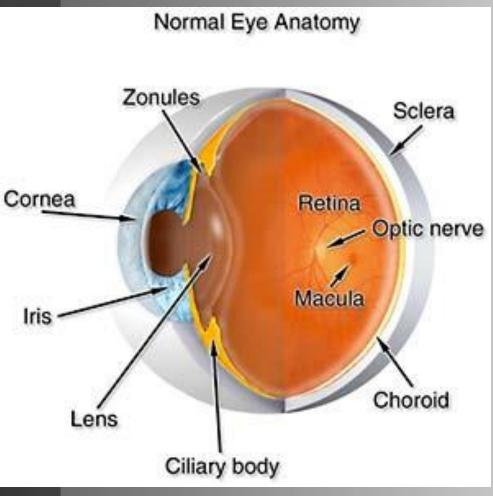



Ear Anatomy

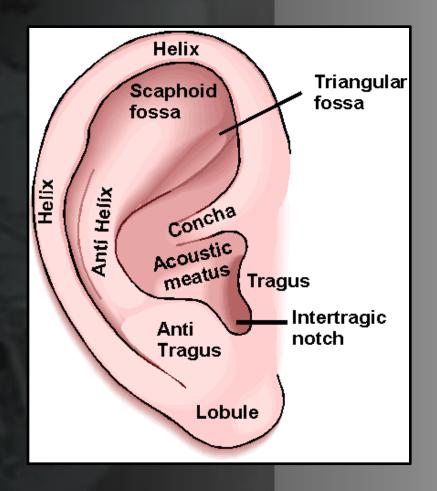

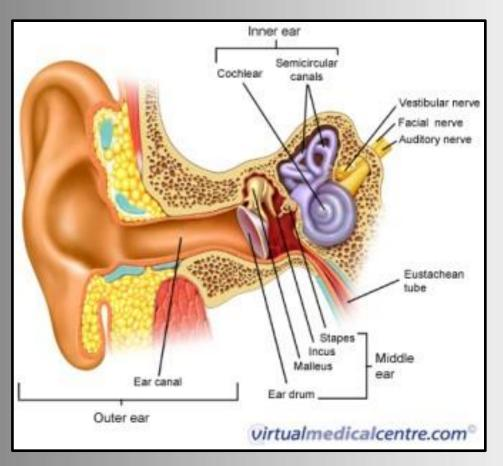



Nasal Anatomy

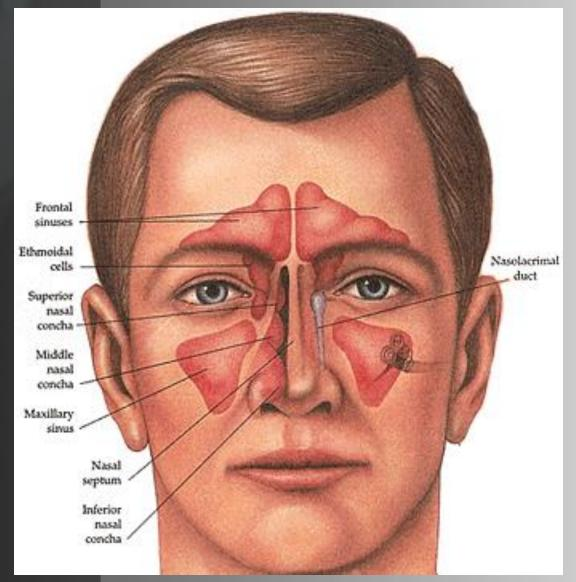



FACIAL FRACTURES



LeFort Fractures

- René LeFort
- Cadaver experiments
- Induced facial trauma
- Classification maxillary fractures
- Did NOT use cannonballs







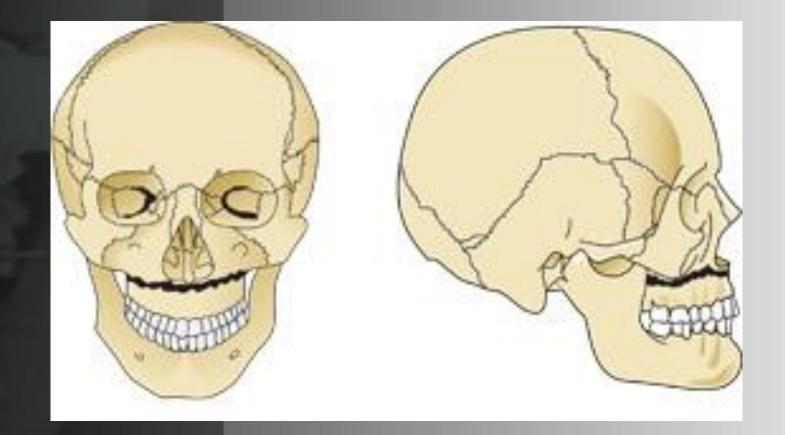



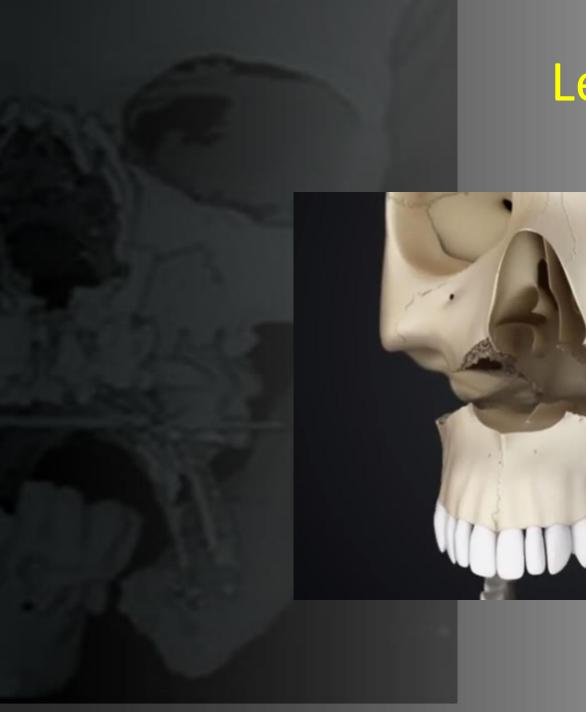

LeFort I

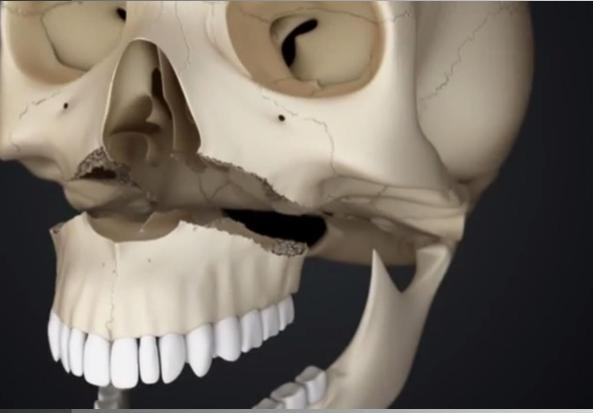





LeFort II

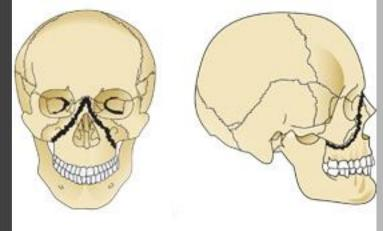



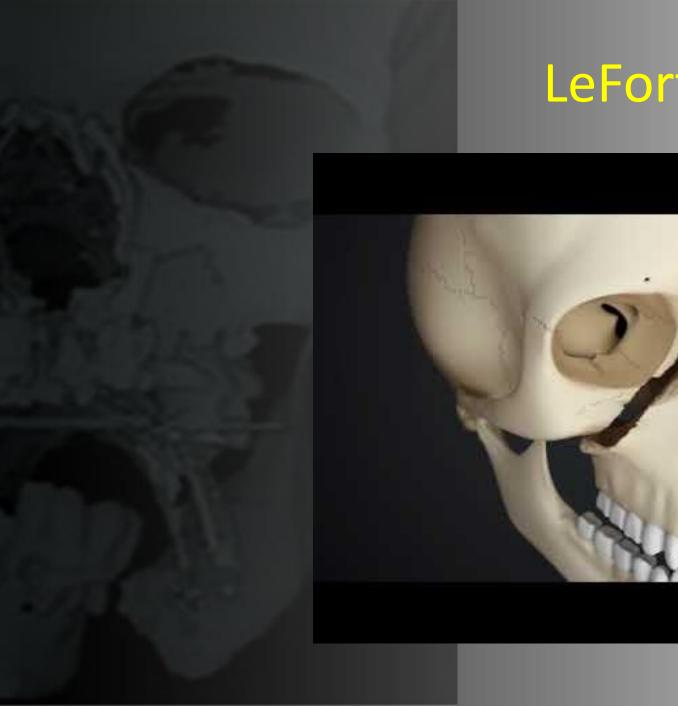









LeFort III

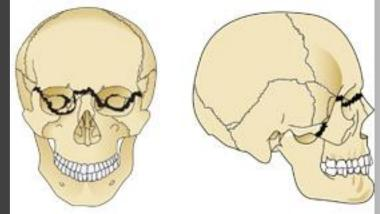



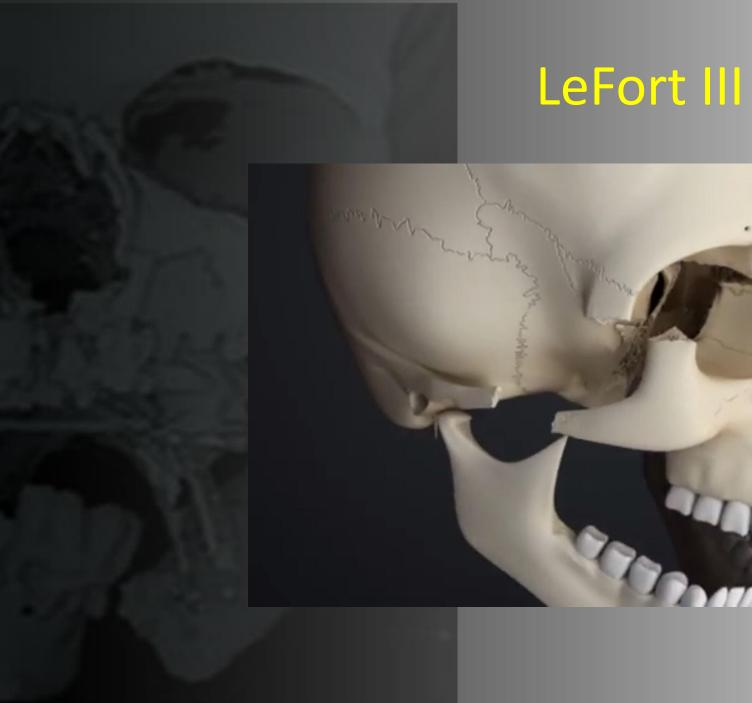





Complications of LeFort Fractures

Airway compromise

Oral hemorrhage

Intracranial hemorrhage

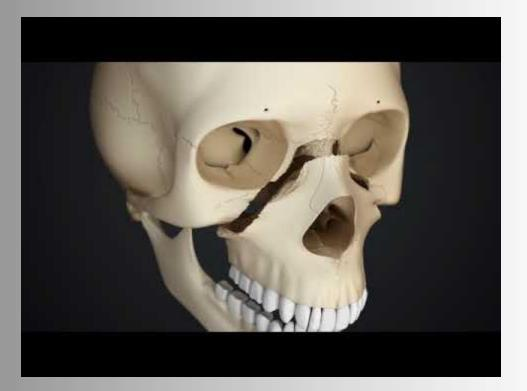

Hard palate and upper teeth mobile during airway management high likelihood of intracranial hemorrhage



Tripod Fracture

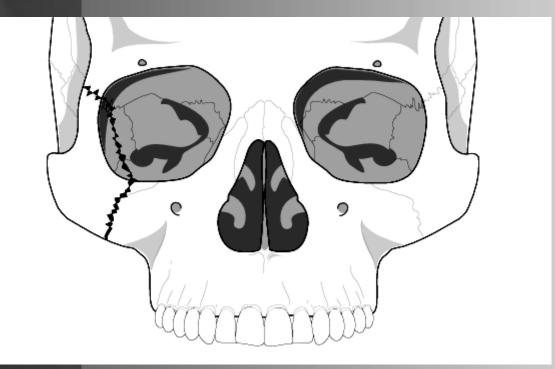



Tripod Fracture

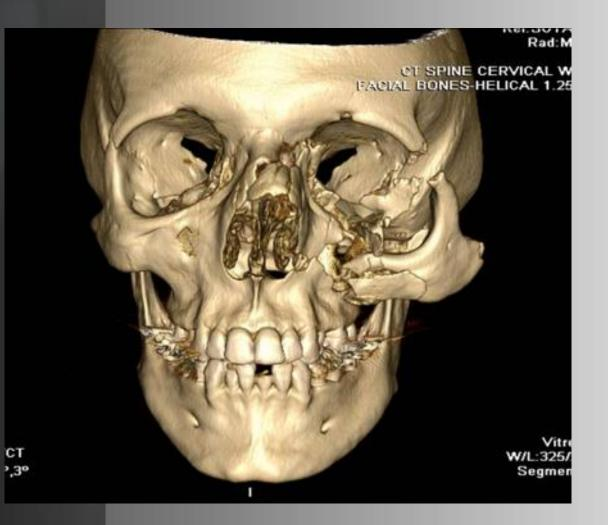



Zygomatic Fracture

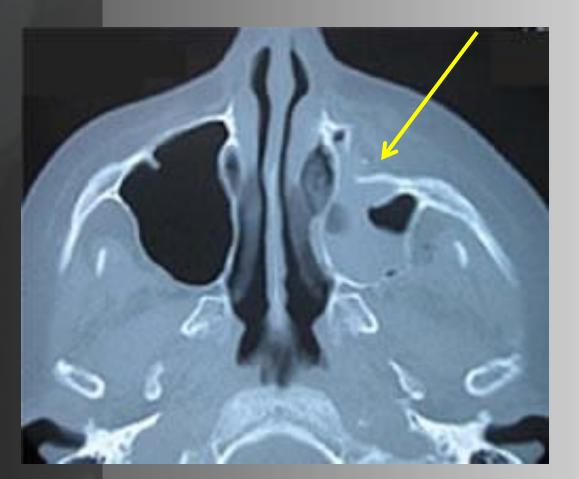



Orbital Wall Fracture

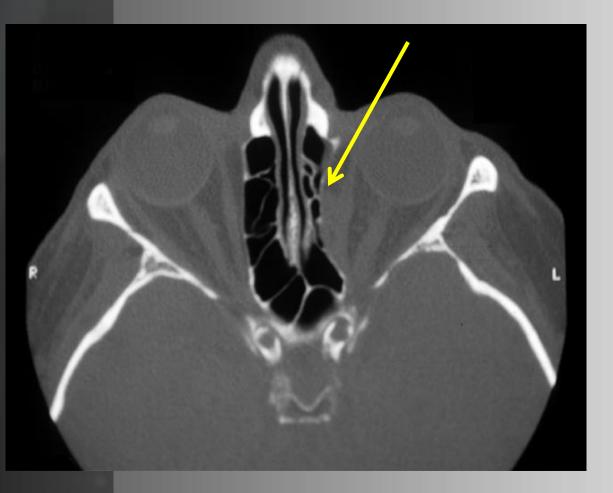



Orbital Blow Out Fracture

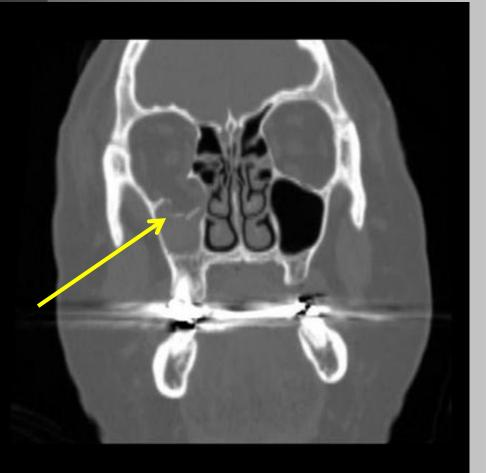

Associated with ocular muscle entrapment



Orbital Blow Out Fractures

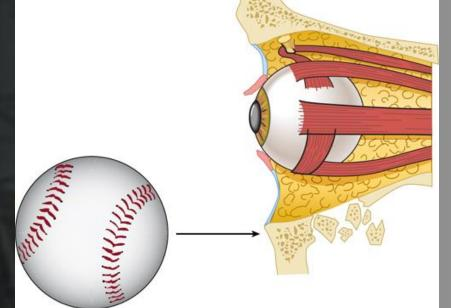

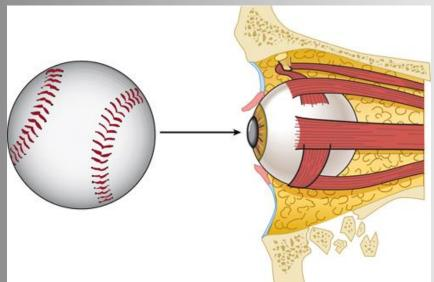



Ocular Muscle Entrapment

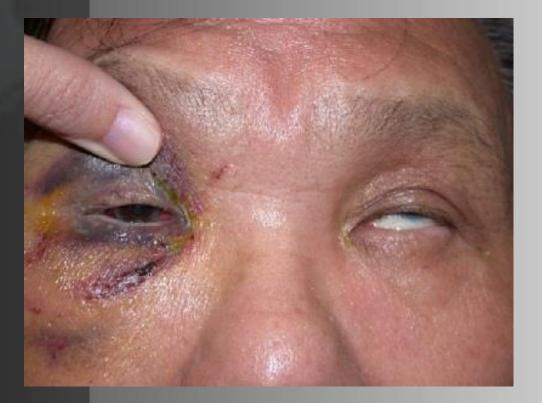



Mandible Fractures

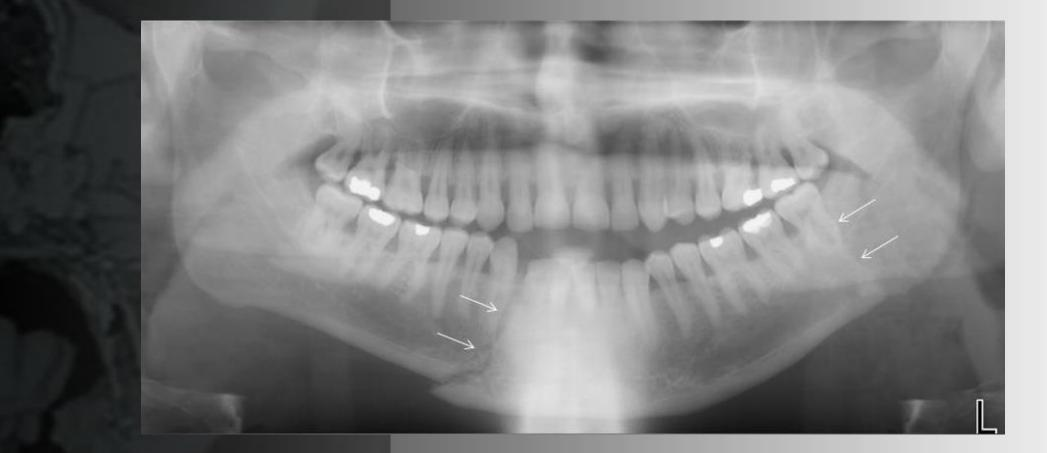

Fractures ALMOST ALWAYS occur in 2 places



Mandible Fracture – Jaw Fixation

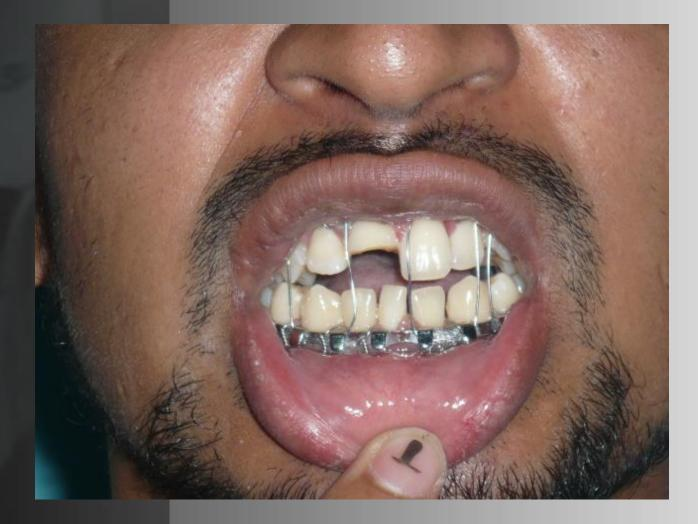

Cut wires if need mobility for airway management



Tooth Fractures

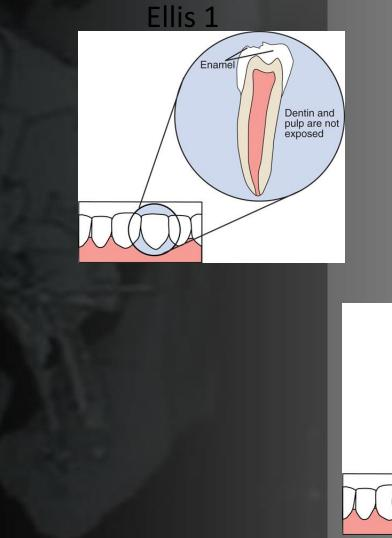

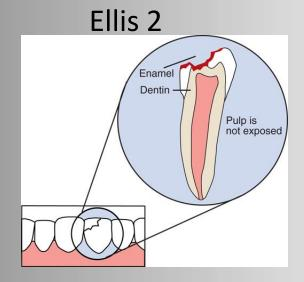

Ellis 3

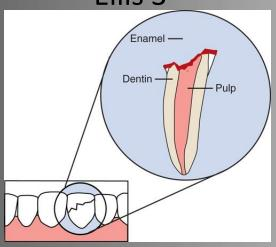



Tooth Avulsion

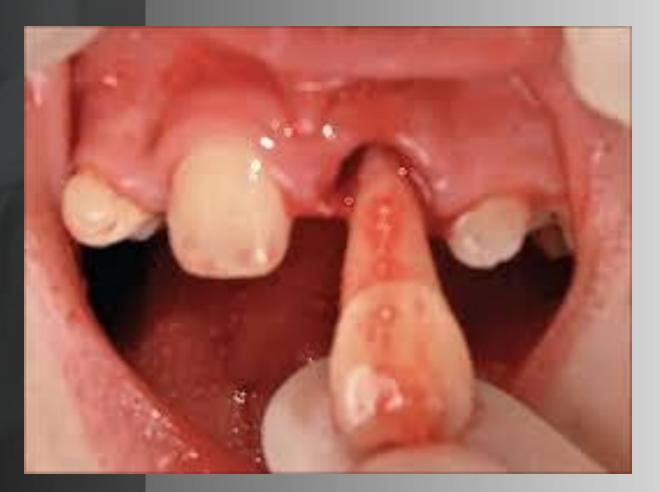

Save in Hank's Solution (Save-A-Tooth brand name) or saline



OCULAR INJURIES



Globe Rupture

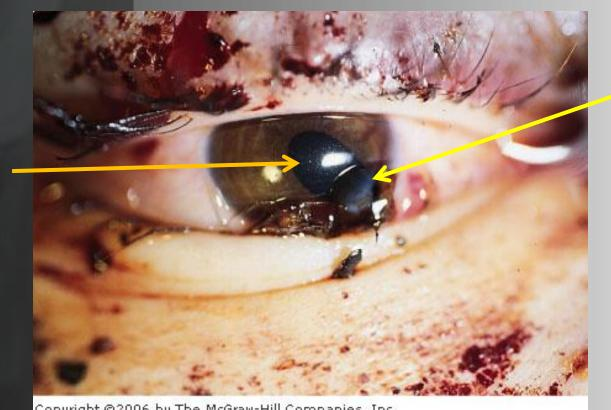

Leaking vitreous

Teardrop Pupil

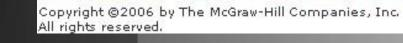



Retinal Detachment

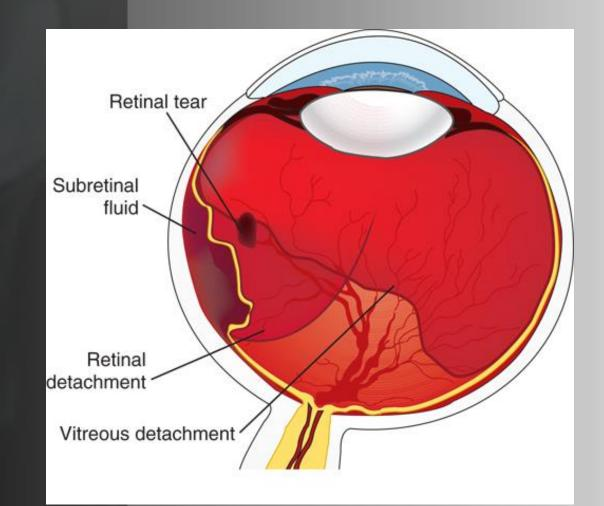



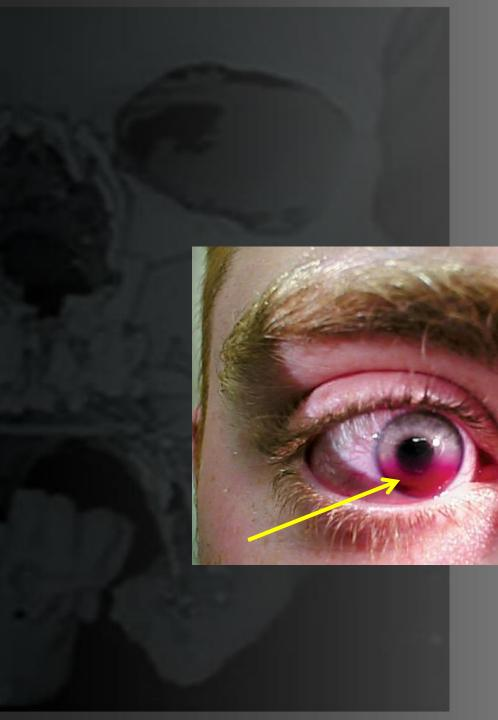

Hyphema

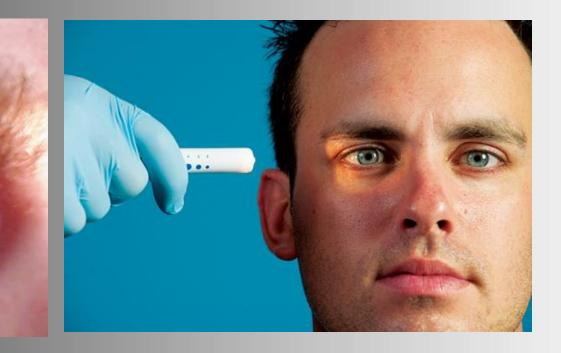





Subconjunctival Hemorrhage

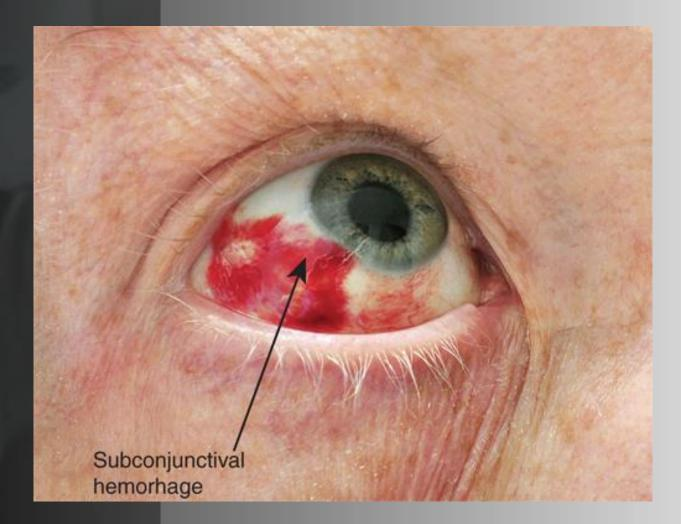





Corneal Injury

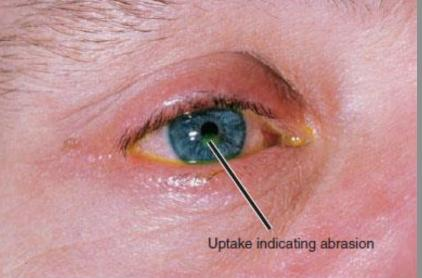

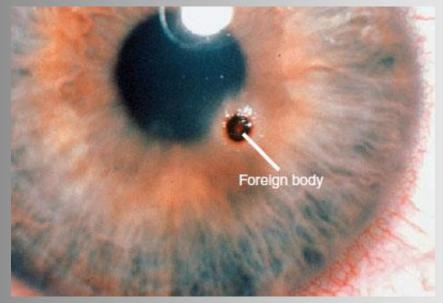



EAR INJURIES



Auricular Hematoma

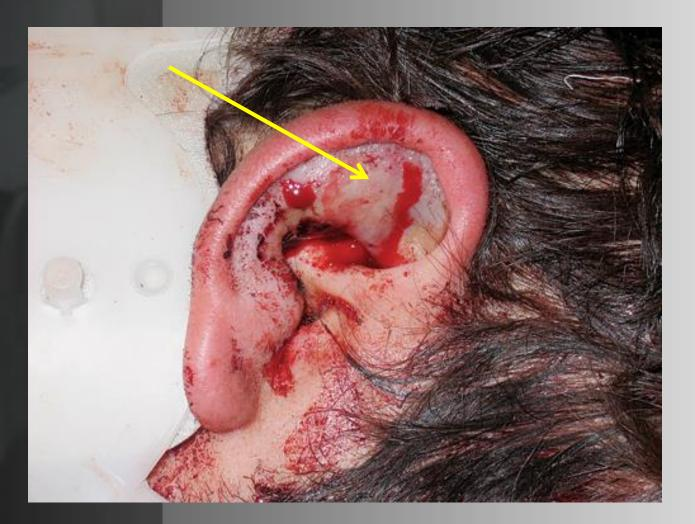



Perforated Tympanic Membrane

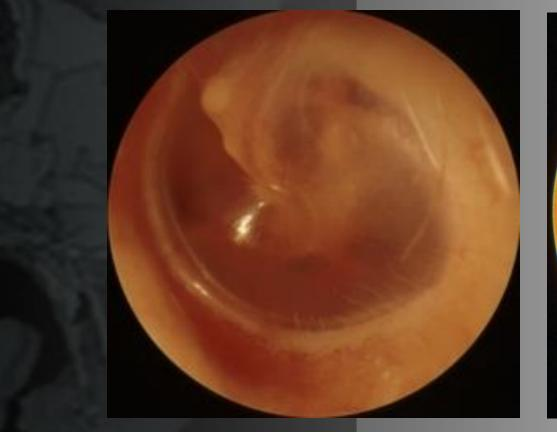

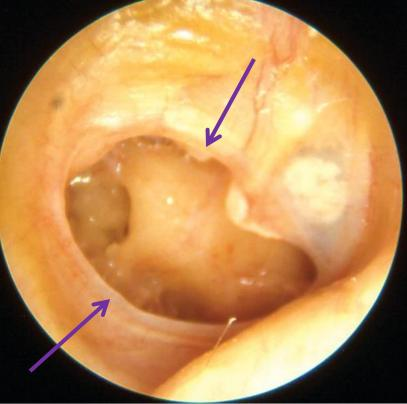

Normal

Perforated



NASAL INJURIES





Nasal Fracture

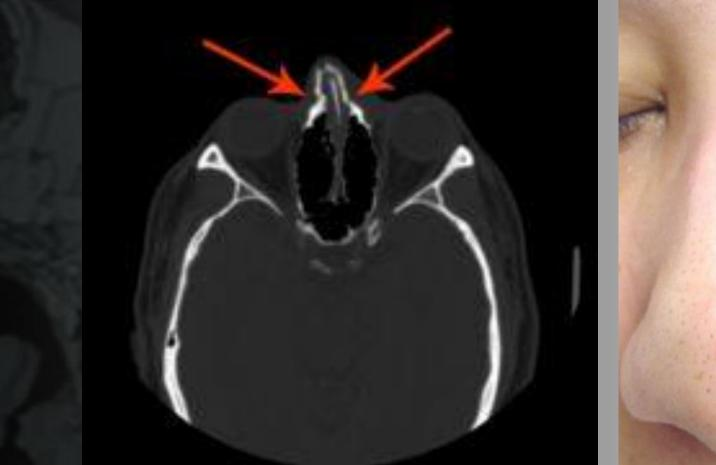

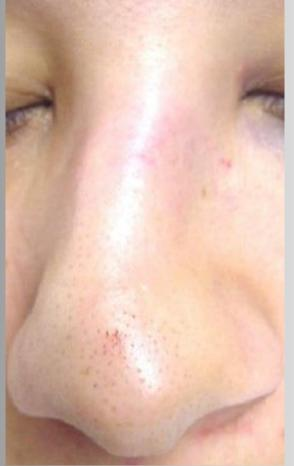



Epistaxis

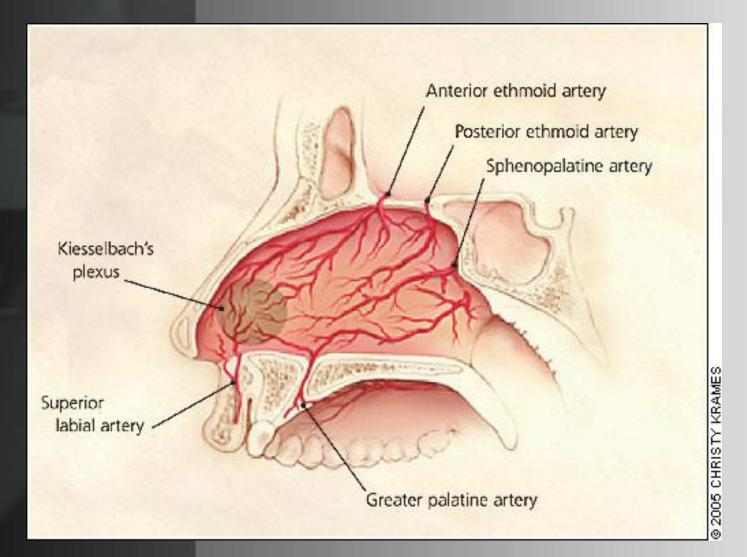



Epistaxis Treatment







Epistaxis Treatment



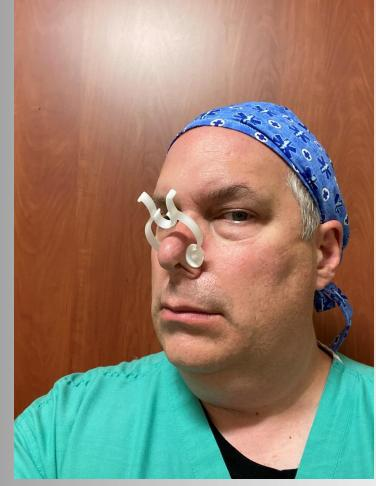



Septal Hematoma

Figure 3. Septal hematoma

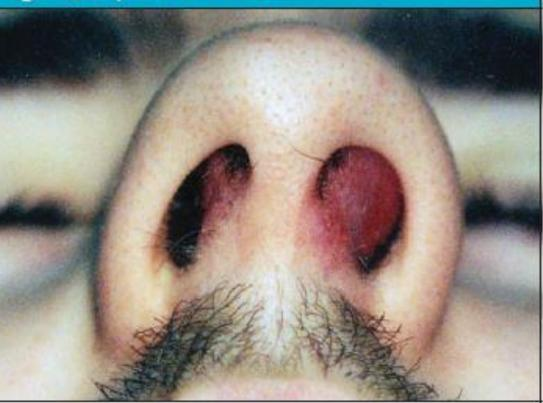

Reproduced with permission from http://www.entusa.com.

Complication of nasal bone fracture



MANAGEMENT



Aggressively Control Hemorrhage

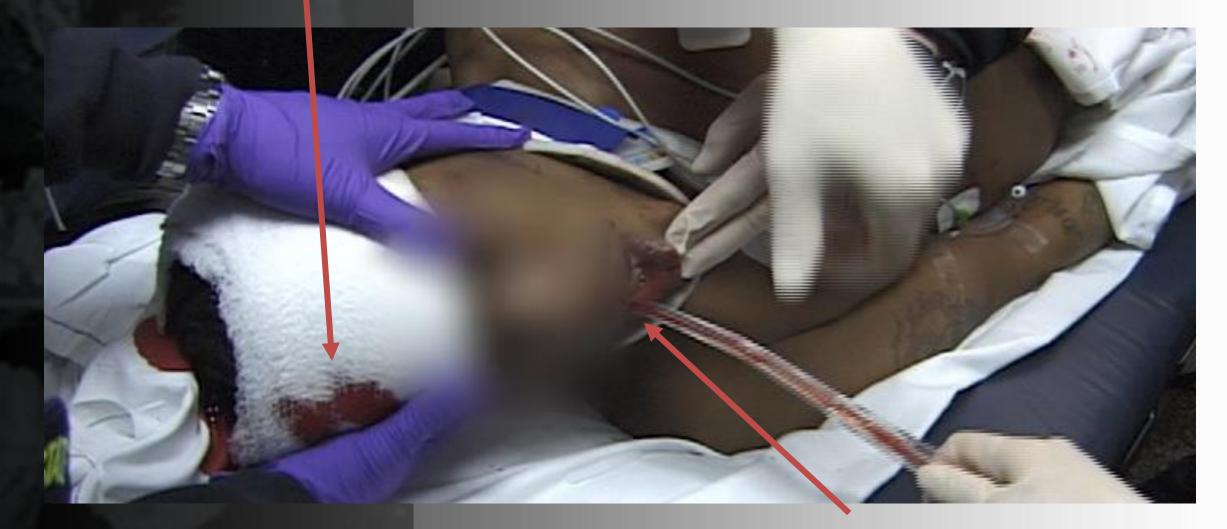

Clear the airway



Airway Control



Protect the Globe

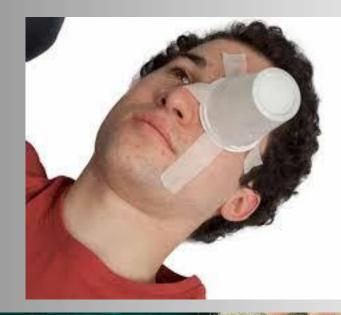

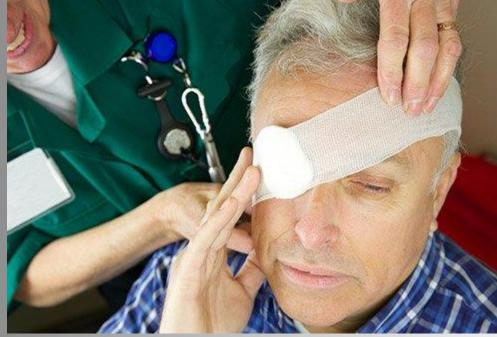



DISPOSITION



Community Center

Trauma Center



CLINICAL PARAMEDICINE

Jeff Myers, DO, EdM, EMT-P, FAEMS, HMFIC EMS Physician and Educator 4408 Milestrip Rd #191 Blasdell, NY 14219 716.984.0470 http://www.clinicalparamedicine.com drj@clinicalparamedicine.com

